

superior vena cava

right pulmonary artery

肺動脈

right atrium

right pulmonary vein

肺靜脈

tricuspid valve

三尖瓣

right ventricle

inferior vena cava

右心房

右心室

左心房

左心室

aortic arch
主動脈

left pulmonary artery

肺動脈瓣

pulmonary valve

left pulmonary vein

mitral valve

二尖瓣

aortic valve

主動脈瓣

left ventricle

interventricular septum

心室中隔

myocardium

心肌層

descending aorta

HEART

心臟



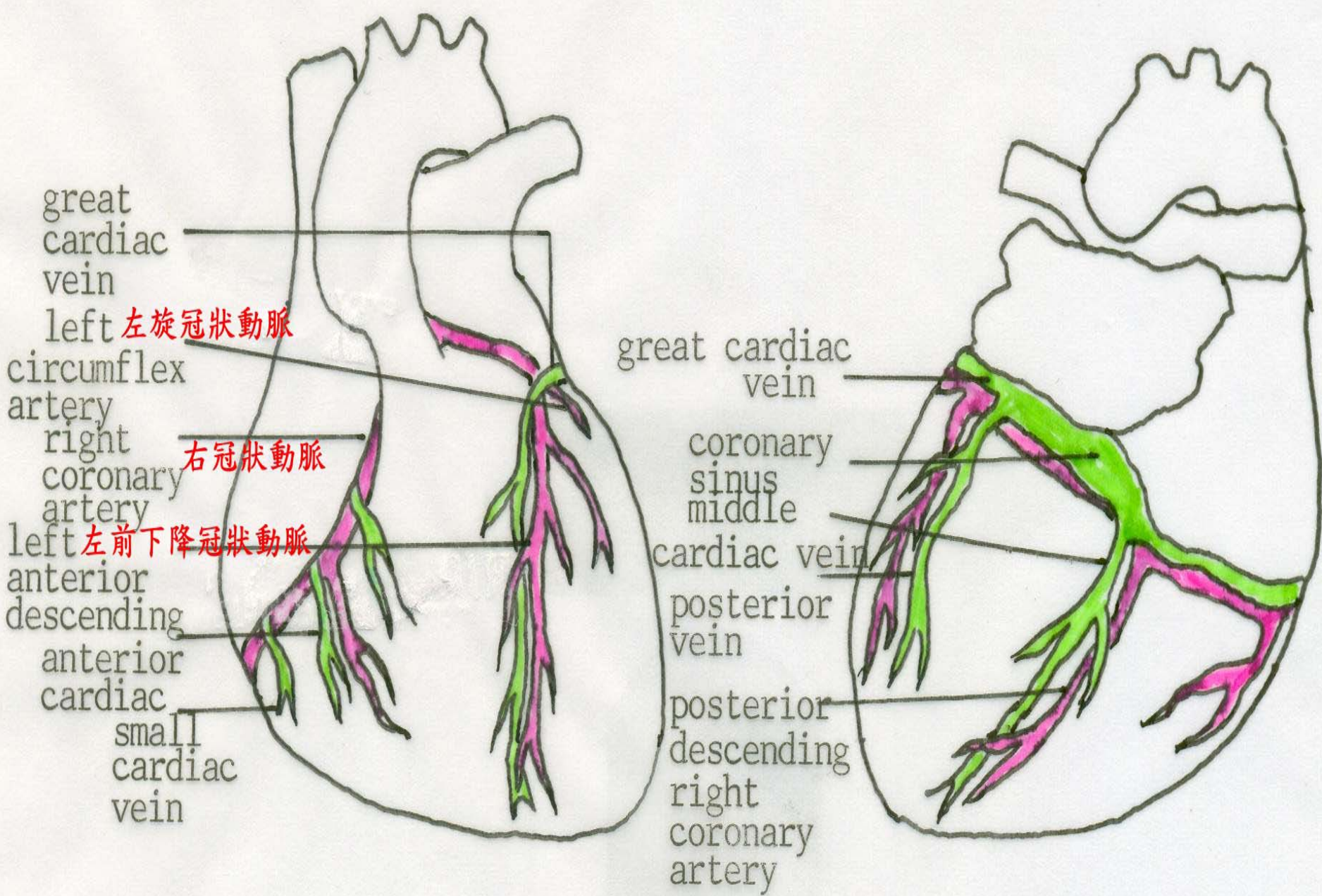

CORONARY VESSELS

心血管



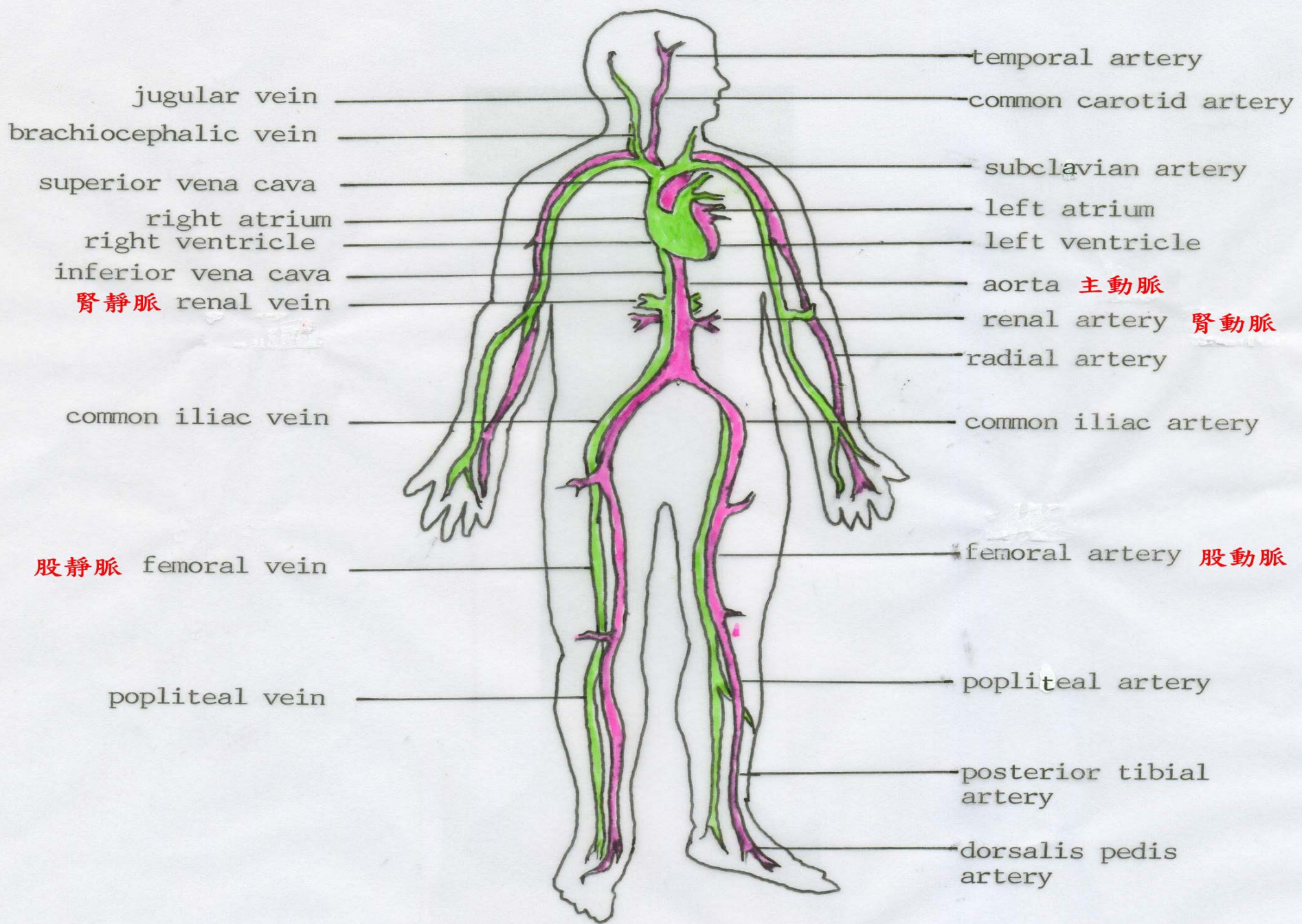

MAJOR BLOOD VESSELS

主要血管

sinoatrial node
(heart's pacemaker,
impulse formation)

internodal tracts

right bundle branch

Purkinje fibers

Bachmann's bundle
(interatrial tract)

atrioventricular
node

Bundle of His

left bundle branch

HEART CONDUCTION SYSTEM

心臟傳導系統





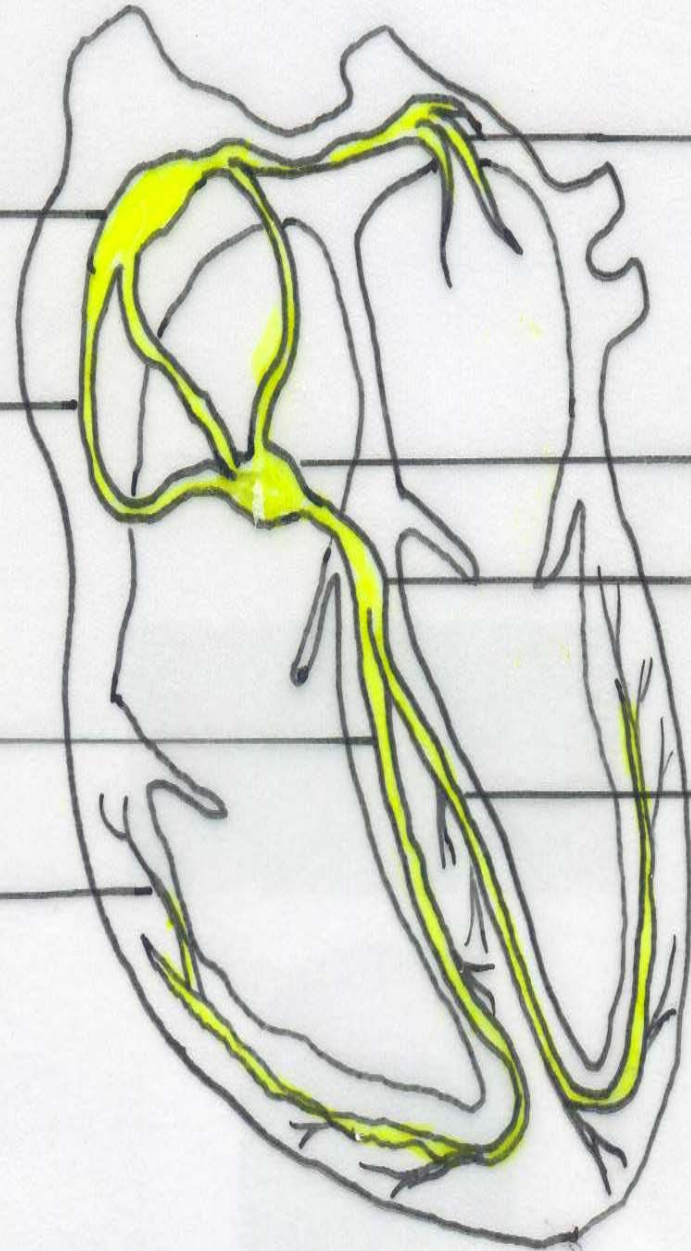

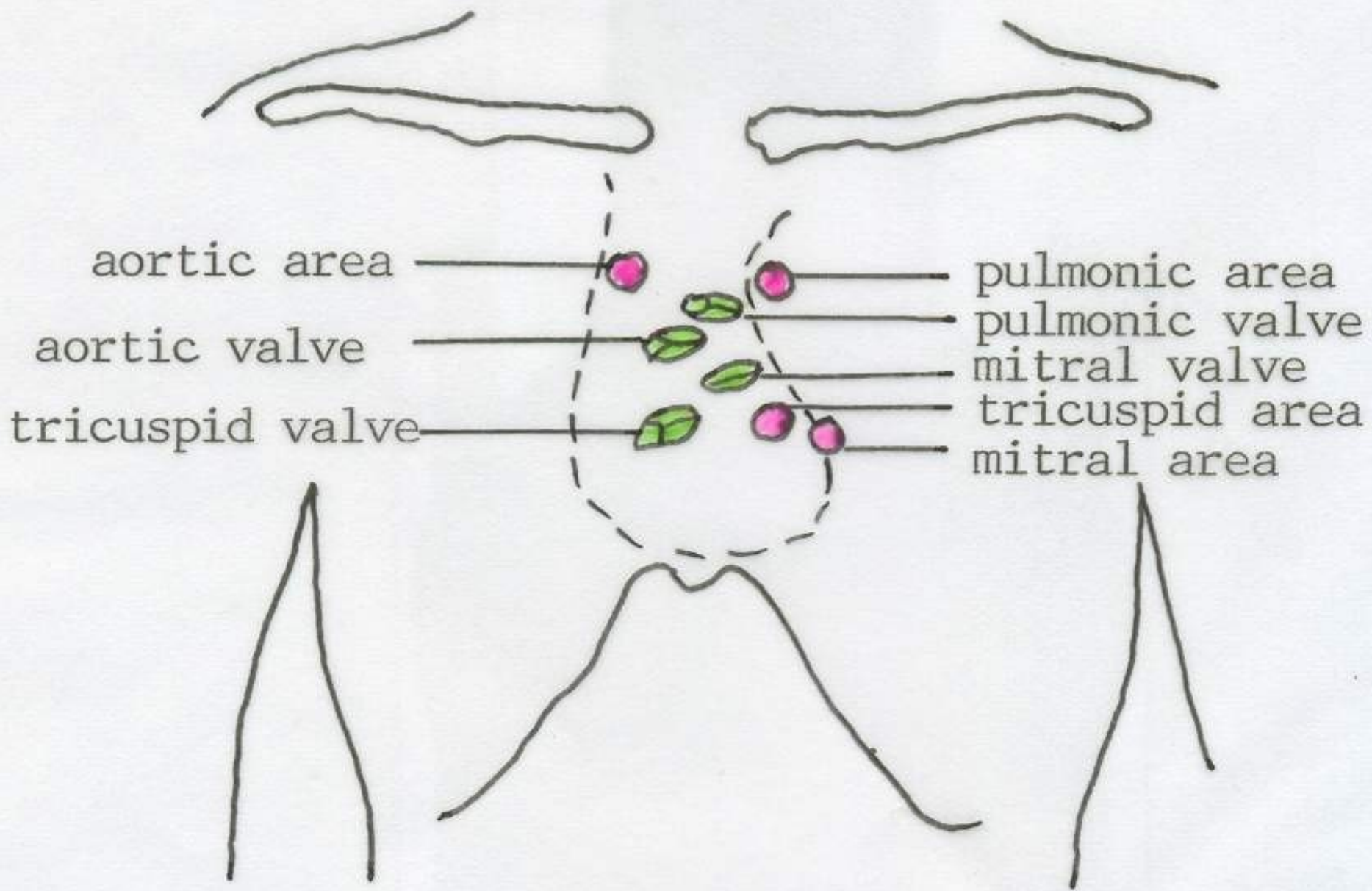

SITES FOR HEART SOUNDS

心音聽診位置